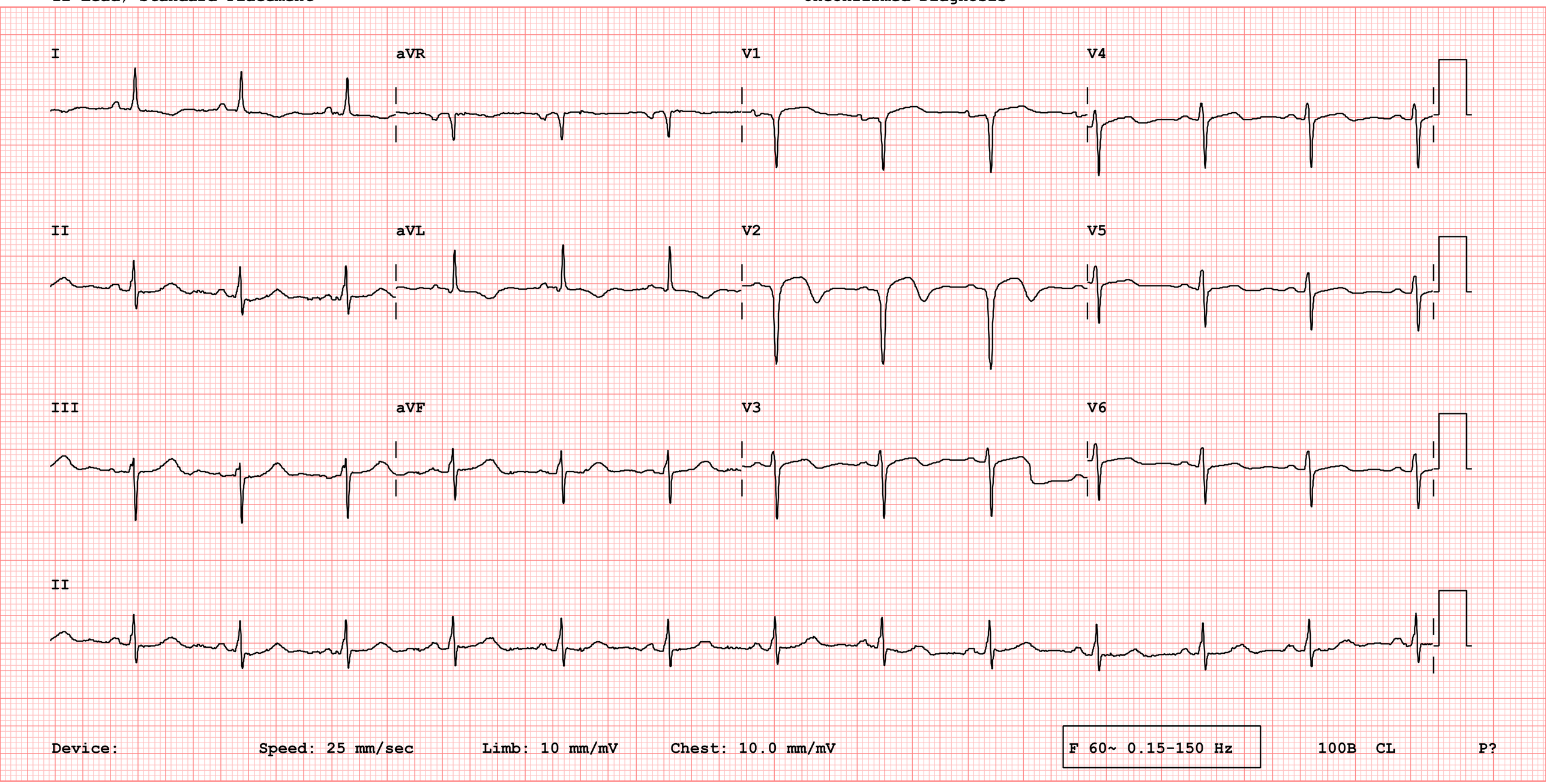
MATETI RAMULU 30/06/2021 17:23:24

58 Years Male SRINIVASA HEART CENTRE,HNK,WGL.

Rate	78	. SINUS RHYTHM.....normal P axis, V-rate 50- 99	
RR	769	. ANTEROSEPTAL INFARCT, AGE INDETERMINATE.....Q >35mS, T neg, V1-V2	
PR	150		
QRSD	83		
QT	411		
QTcB	469		
QTcF	449		
--AXIS--			
P	25		
QRS	6		
T	114		

- ABNORMAL ECG -

12 Lead; Standard Placement Unconfirmed Diagnosis



Device: Speed: 25 mm/sec Limb: 10 mm/mV Chest: 10.0 mm/mV F 60~ 0.15-150 Hz 100B CL P?